



WELCARE
Health Systems

Apollo Multispeciality Hospitals Limited

Kolkata,

Retinopathy Screening Report

Patient Name	Mrs. ROKSANA AKTAR	Date	Jan 13, 2023
Teleopia ID	230113128	Age	38
Center Patient ID	AMHL.0002075253	Gender	Female

Ophthalmologist Report:

Both Eyes Normal Fundus No Apparent Retinopathy Changes Noted.



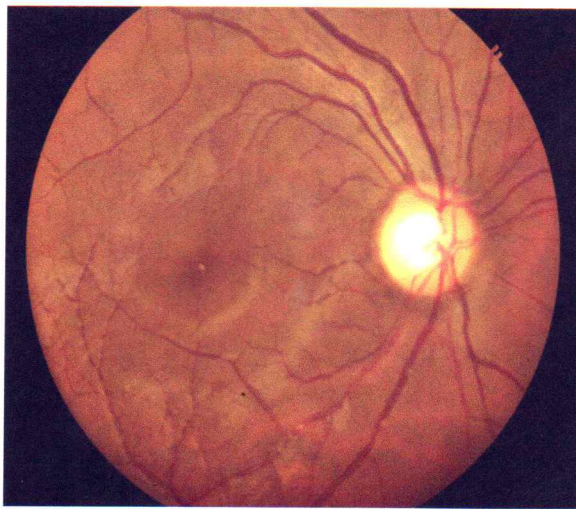

Right Retina



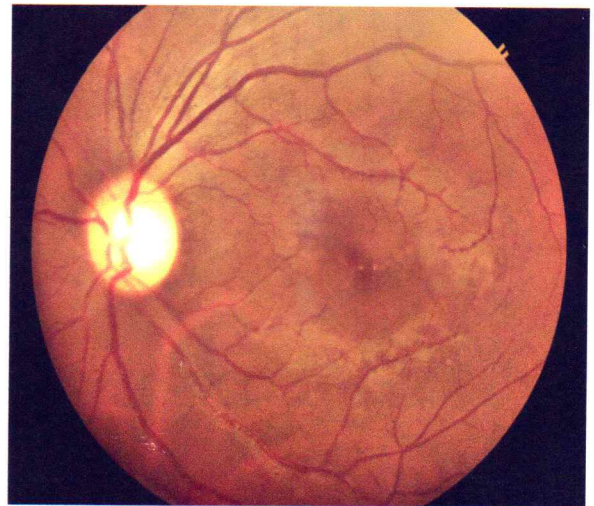

Left Retina



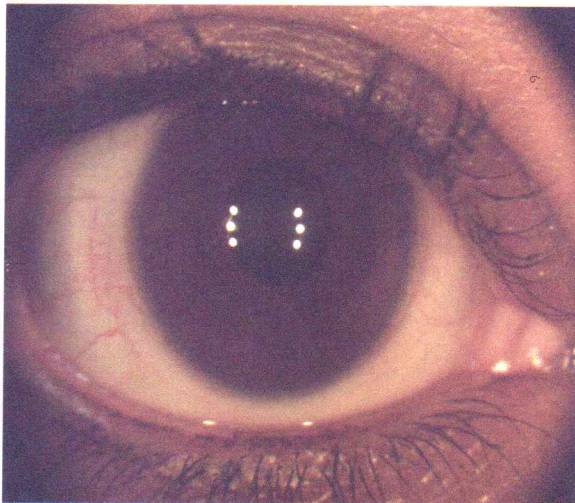

Right Cornea



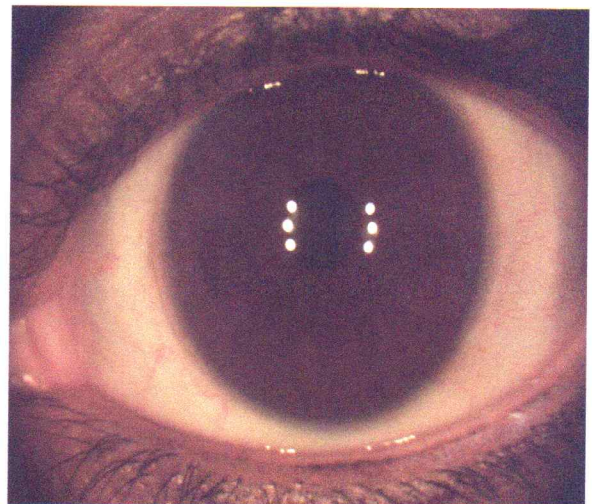

Left Cornea

Ophthalmologist
Dr. Senthil MBBS DO FICO
Reg No 65701

Note: Tele-Opia prescreen vision images are obtained for screening purposes only. The reports are based on ETDRS criteria and provided by qualified ophthalmologists. The information obtained from this screening is considered a preliminary result only and does not constitute confirmation of an absence of vision problems. Periodic Comprehensive Examination by an ophthalmologist will ensure healthy vision and is recommended.