



ডেল্টা হাসপাতাল লিমিটেড

Delta Hospital Limited



HN ID : H2310006823
 Name : MD. RAFIQUUL ISLAM
 Age : 53Y 10M 6D
 Address : HOUSE-51, PAKHILA, BOROLAKHA, MOULVIBAZAR



Visit ID : C12406078853
 Visit Date : 06 Jun 2024
 Visit Time : 10:33 AM

Chief Complaints

- Discomfort in throat

Diagnosis

- Chronic Laryngitis
- Chronic Tonsillitis

Handwritten note: H2310006823

R_x

- Neotison Spray
 ২ চাপ নাকের প্রতি ছিদ্রে দিনে x ১২ ঘণ্টা পর পর - ১ মাস
- TABLET MONTAIR 10MG (MONTELUKAST)
 0+0+1 - After meal - 1 - Month
- Tab.Anulid(400mg)
 1+0+1 - After meal - 1 - week
- Tab.Neopem(200mg)
 1+1+1 - After meal - 1 - week
- Tab. Biltin 20 mg
 ১ + 0 + 0 - খাওয়ার পরে - 1 - Month
- TABLET RUPA 10 MG (RUPATADINE)
 0+0+1 - After meal - 1 - month
- TABLET DOXIVA 200MG TAB (DOXOPHYLLINE)
 1+0+1 - After meal - 3 - week

Advice

- Speech Therapy



Handwritten note: Nebulization of Winstelpin ৩০০ (1:3) - ২২/৬

Handwritten note: Nebulization of BUDICORT ৪০০ (1:3) - ২২/৬

Handwritten note: steam spray

Handwritten signature and stamp of Dr. K.M. Reza-ul-Haq

DR. K.M. REZA-UL-HAQ
 MBBS, FCPS
 ASSOCIATE PROFESSOR
 (ENT - Head & Neck Surgery)

Printing Date & Time : 06-06-2024 10:33 AM
 Software By :: Mysoft Limited

Delta Medical College & Hospital

26/2 Principal Abul Kashem Road, Mirpur-1, Dhaka-1216

**Video Naso- Pharyngo- Laryngoscopy
Department of ENT and Head-Neck Surgery**

Thank you for your kind referral

Name: Rafiqul Islam

Age: 53 yrs

Date: 18/05/24

Nose: NAD.

Nasopharynx: NAD:

Oropharynx: NAD.

Hypopharynx and Larynx: No swelling or ulceration seen. Both vocal cords are thickened ,free and mobile. Airway adequate

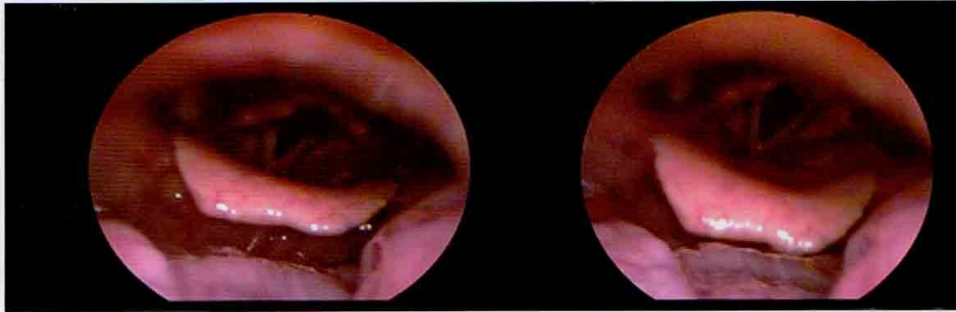

Comment: Thickened both vocal cords.

Prof. Dr. Mohammed Yousuf

MBBS, MCPS, DLO, FCPS (ENT & HNS)

Professor & Head of the dept. of ENT & HNS.

Delta Medical College & Hospital

*Seen by Sirt.
for Amin
18/5/2024*