

# UNIVERSAL MEDICAL COLLEGE & HOSPITAL LTD.

74 G/75, Peacock Square, new airport Road, Mohakhali, Dhaka  
Tel: +88029122689-90, 01841480000, E-mail: info@ayshamemorialhospital.com.

Identity No.	D-220615013300	Visit Date	15 June, 2022
Patient Name	Golam Faruque	Age / Sex	60 / Male
History	N/A	Instrument	Olympus CV 150
Referrer	Dr. Ashique Ahmed Bhuiyan MBBS, MD(Hepatology)	Bed	OPD

## ENDOSCOPIC PROCEDURE REPORT

Procedure : EVL

Indication : N/A

Medication : Pofol-100ml & Fentanyl-2ml

### Findings :

#### Oesophagus :

Multiple columns of grade III-IV varices noted.

#### Procedure :

EVL done using 7 shooter oesophageal banding device with full aseptic precaution. Three bands applied to the oesophageal varices from lower end of oesophagus spirally from below upwards. Haemostasis ensured. Pre and post EVL Sessions uneventful.

Advice : Follow up endoscopy of UGIT after 1 month.

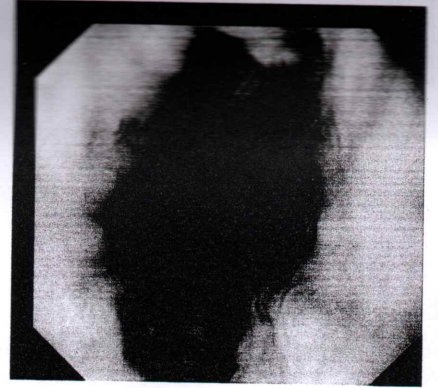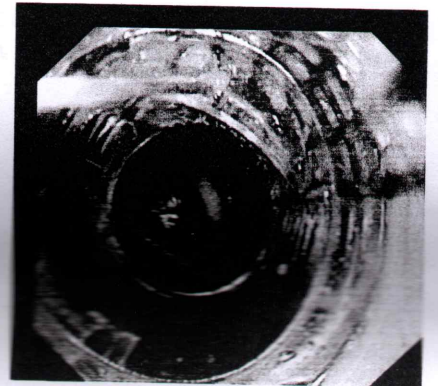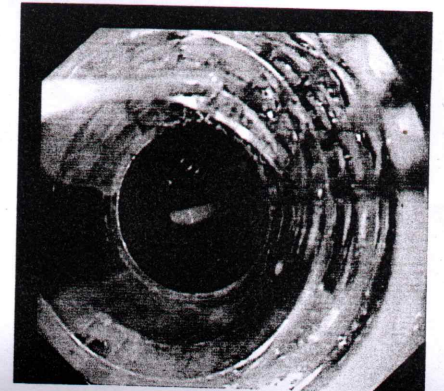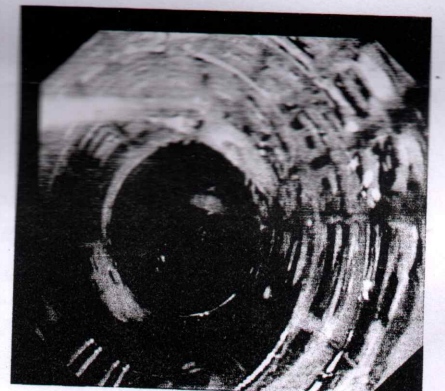

*Ashique*  
15.6.22

Dr. Ashique Ahmed Bhuiyan

MBBS, MD(Hepatology)

Liver, Gastroenterology & Medicine Specialist.

Universal Medical College Hospital, Dhaka.