

COLONOSCOPY REPORT



Patient Information

Patient Name : MRS. SOSAMA RANI
Age / Gender : 56 Yrs 4 Mth
UHID : 1001127222
Ref. by : : AIGS DOCTOR

Bill No : ASOP240029966
Bill Date : 28-02-2024 10:38:11
Reporting No : ASSRG2400007773
Reporting Date : 28-02-2024 18:46:03

Asian Institute of
Gastroenterology

IILIO COLONOSCOPY

Clinical Diagnosis :

Medication :

FINDINGS

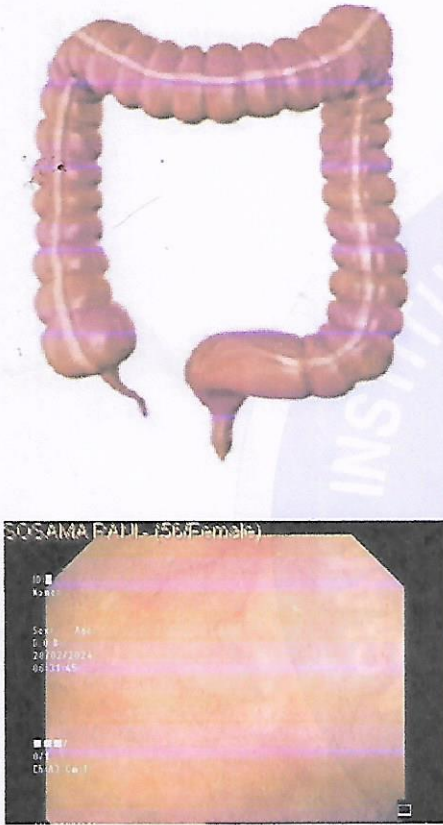

Rectum	NORMAL
Sigmoid	NORMAL
Descending Colon	NORMAL
Transverse Colon	NORMAL
Ascending Colon	NORMAL
Caecum	NORMAL
Ileum	NORMAL

Biopsy :

IMPRESSION

**NORMAL COLONOSCOPIC STUDY
SKIN TAG +**

Dr. D. Nageshwar Reddy
Chief Gastroenterologist



Jr.
DR. JAHANGEER (R)
CONSULTANT

Recognised as Centre of Excellence by World Organisation of Digestive Endoscopy