



NAME: MR HOSSAIN MD ANOWAR

HOSPITAL ID: 11564399

AGE: 31YRS

DATE: 19/12/2023

SEX: MALE

TRANS ESOPHAGEAL ECHOCARDIOGRAPHY

- PROCEDURE DONE UNDER LOCAL ANAESTHESIA
- UNDER STRICT ASEPTIC PRECAUTIONS

DIAGNOSIS

- DILATED RA/RV
- OS ATRIAL SEPTAL DEFECT (MEASSURING 20mm)
- SHORT AORTIC RIM.REST OF THE RIMS ADEQUATE
- NO VEGETATION
- NO VSD/PFO
- NORMAL PULMONARY VENOUS DRAINAGE

DONE BY : DR.SANDESH PRABHU

CONSULTANT CARDIOLOGIST

Manipal Hospital Whitefield

143, 212-215, EPIP Industrial Area, Hoodi Village, KR Puram Hobli, Bengaluru 560066, Karnataka
P 080 2502 7000, 1800 102 5555

Manipal Health Enterprises Pvt. Ltd.

CIN: U85110KA2010PTC052540

Regd. Off. The Annexe, #98/2, Rustom Bagh, HAL Airport Road, Bengaluru 560 017, Karnataka
P +91 80 4936 0300 | E info@manipalhospitals.com | www.manipalhospitals.com



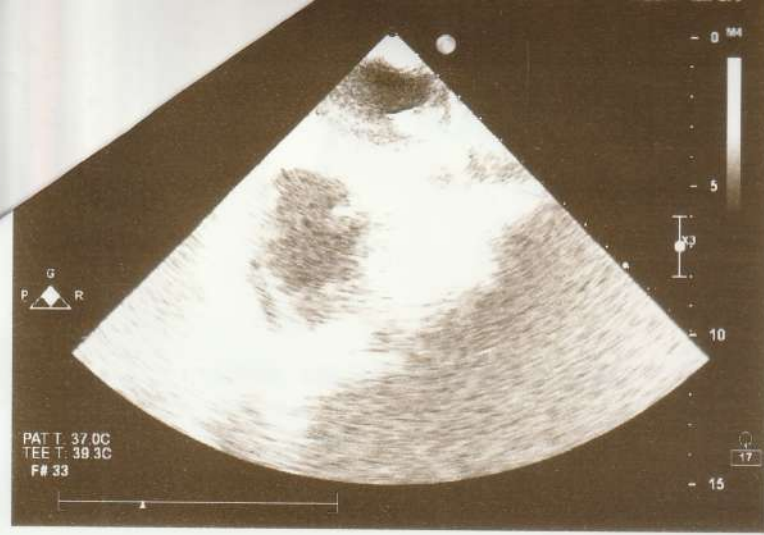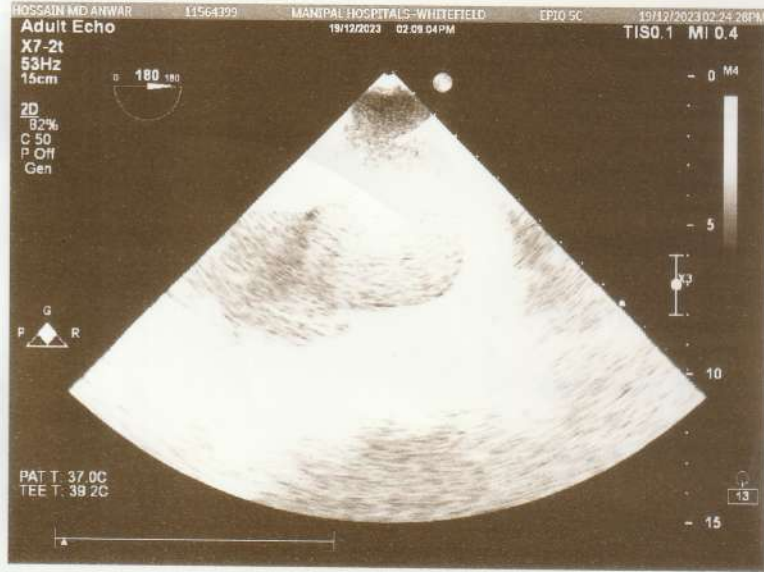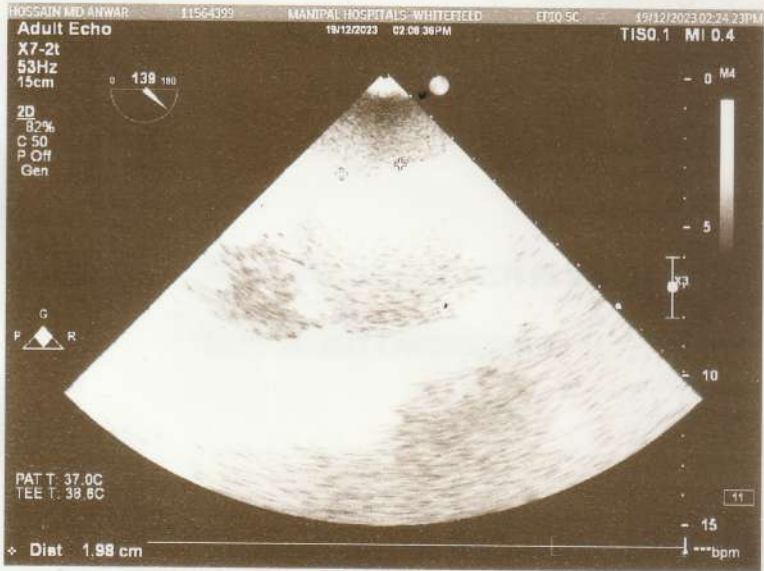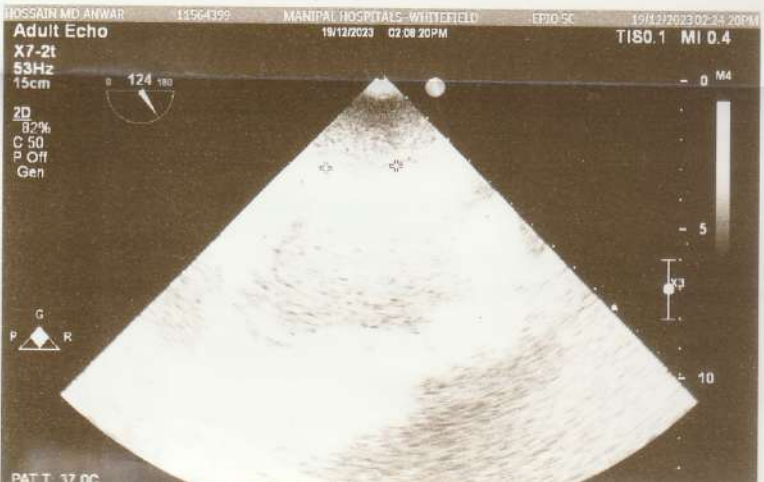



Name	: Mr HOSSAIN MD ANOWER	Hospital No	: MH011564399
Age / Sex	: 31 yrs / Male	Episode No	: O01001622869
Doctor	: Dr Anoop K R	Episode Date	: 18/12/2023
Department	: GASTROENTEROLOGY MEDICAL MHW	Execute Date	: 18 Dec 2023

ECHO CARDIOGRAPHY REPORT

DIMENSIONS

M-MODE MEASUREMENTS

	TEST VALUES	NORMAL VALUES
AORTA	20	20-37 MMS
LA	33	24-40 MMS
LVIDD	37	37-53 MMS
LVIDS	25	24-36 MMS
IVSD	09	6-12 MMS
LVPWD	09	6-12 MMS
EF	60	>50%
FS	30	
RVIDD		6-23 MMS

VALVES

MITRAL VALVE NORMAL
 TRICUSPID VALVE NORMAL
 AORTIC VALVE NORMAL
 PULMONARY VALVE NORMAL

CHAMBERS

LEFT ATRIUM NORMAL
 RIGHT ATRIUM DILATED
 LEFT VENTRICLE NORMAL
 RIGHT VENTRICLE DILATED
 NORMAL RV FUNCTION(TAPSE-29mm)

SEPTAE

IVS INTACT
 IAS OS ASD(LEFT TO RIGHT SHUNT
 MEASURING-20mm)

GREAT VESSELS

AORTA NORMAL
 PULMONARY ARTERY DILATED MAIN PULMONARY ARTERY
 (28mm)
 PERICARDIUM NORMAL

Manipal Hospital Whitefield

143, 212-215, EPIP Industrial Area, Hoodi Village, KR Puram Hobli, Bengaluru 560066, Karnataka
 P 080 2502 7000, 1800 102 5555

Manipal Health Enterprises Pvt. Ltd.

Regd. Off. The Annexe, #98/2, Rustom Bagh, HAL Airport Road, Bengaluru 560 017, Karnataka
 P +91 80 4936 0300 | E info@manipalhospitals.com | www.manipalhospitals.com



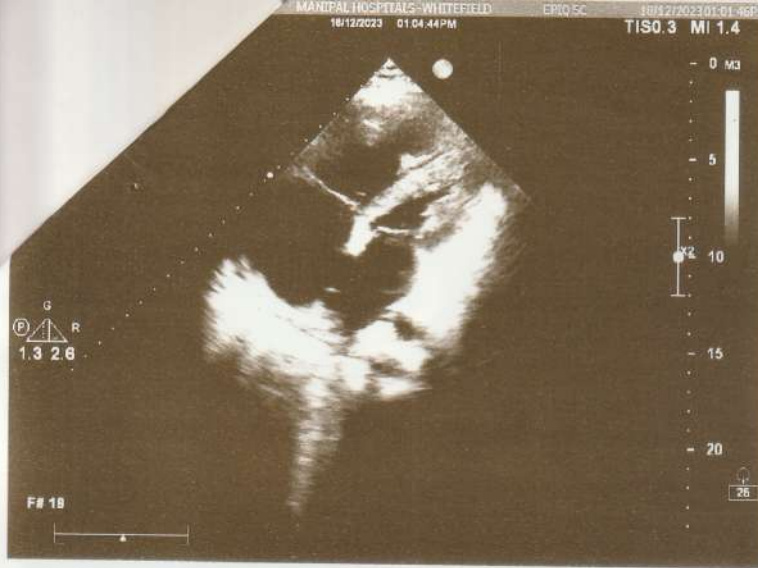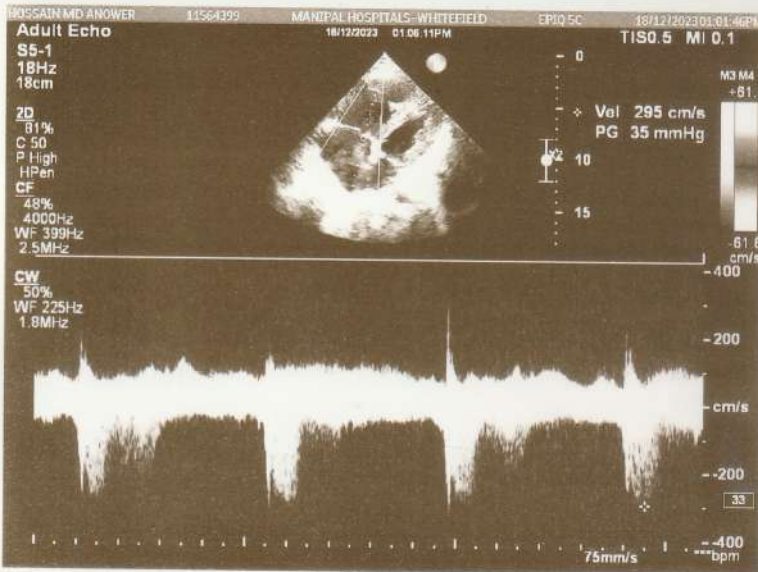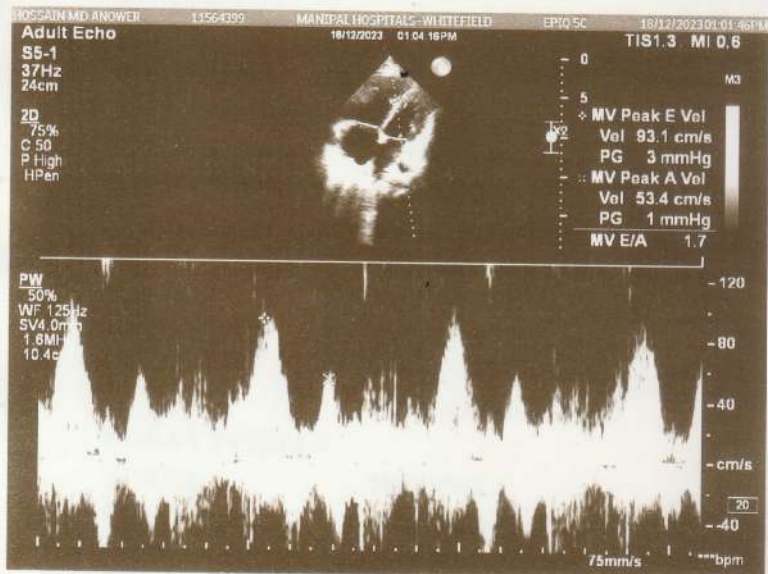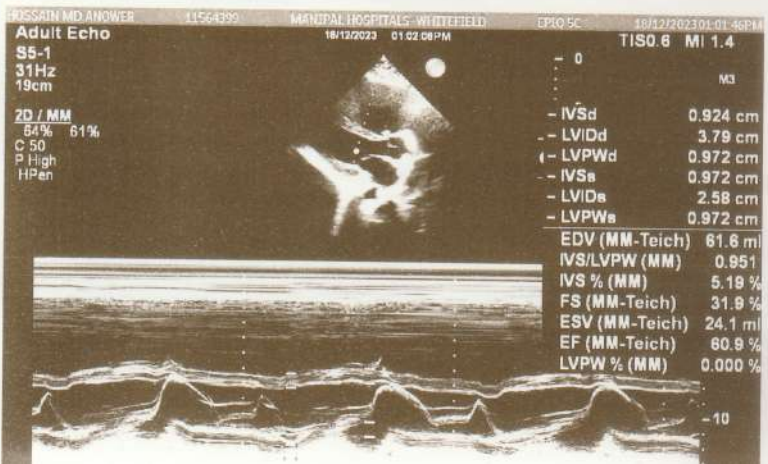



Vydehi Institute of Cardiac Sciences

82, EPIP Area, Whitefield, Bangalore - 560 066. Ph : 080-28413381/82/83/84/85
Fax : 080-2841 2956 Email : info@vims.ac.in Web : www.vims.ac.in



TO WHOMSO EVER IT MAY CONCERN

This is certify that: Mr. MD. Anower, Age/Sex: 31yrs/M, Hosp No: 8651909, S/o. MD. Asaraf Hossain , Gidhni Para (Vill), Charbag Danga (PO), Chapainawabganj (PS), Raj shahin -6302 (Dist) , Bangladesh. He has been diagnosed have the following OS, ASD Lt to Rt shunt , dilated main pulmonary artery, Dilated RA & RV. He needs ASD closure the cost of surgery is 2,50,000/- (Rupees:Two lakh Fifty Thousands only) . This is for your kind information

Trust that you would oblige and do the needful.

Dr. Durgaprasad Reddy,
Professor & HOD - CTVS
Vydehi Institute of Medical
Sciences & Research Centre
#82, EPIP Area, Whitefield
Bangalore - 560 066.

Your's Faithfully,
[Signature]
Dr. Durgaprasad Reddy
Professor & HOD
Dept of Cardiac Sciences
VIMS & RC, BANGALORE.

Place: Bangalore
Date: 21/12/2023



URN : MH011564399

OUTPATIENT RECORD

Hospital No: MH011564399	Visit No: O01001622863
Name: MR HOSSAIN MD ANOWER	Age/Sex: 31 Yrs/Male
Doctor Name: DR ANOOP K R	Specialty: GASTROENTEROLOGY MEDICAL
Date: 18/12/2023 11:15AM	MHW

Diagnosis

?GERD
Allergic rhinitis

Assessment Notes

Comorbidities: ?Allergic rhinitis
Regular medications: Nil
Previous significant medical/ surgical history: S/p Open appendicectomy in Childhood

H/o Abdominal bloating- 2yrs, on/off, usually with heavy food,
Heartburn with belching and acid regurgitation, on/off
Appetite: Good, Weight gain+
Bowel movements: Incomplete evacuation
No Dysphagia, Vomiting, Jaundice, Fever,
No addictions

O/E:

GPE: Central obesity
P/A: Soft, no organomegaly
CVS: ? Fixed S2 split

Planning Notes

Rx:
Cap. Rablet D 1-0-0* 1month (Before food)
Syp. Looz 15ml 0-0-1* 1month
Follow up Advice
Review with reports

Recommendation Notes

Upper GI endoscopy tomorrow (To come fasting)
ECHO to r/o ASD
USG Abdomen/ pelvis- Dyspepsia

Dr Anoop K R
MBBS, MD (Internal Medicine), DNB (Gastroenterology)
Reg. No.: 79729

- 080-25027276

Seek medical help if:

- The initial symptoms get aggravated
 - Any new symptoms (like breathlessness, bleeding etc.) is causing concern.
- In case of emergencies contact 080-25027100

anoop.kr@manipalhospitals.com

ECHO: OS - ASD.

r Dilated MPA/
Dilated RA

PASP -> 4cm Hg

Advice:

- To meet Dr. Sandesh

(Room No. 28)