

অধ্যাপক ডাঃ মোঃ শফিকুল ইসলাম

এমবিবিএস, এমএস, পিএইচডি (জাপান)
ফেলো, এন্ডোভাসকুলার এন্ড স্ট্রোক সার্জারী
(জাপান, ভারত, জার্মানী)
বিকল্পীয় প্রধান, নিউরোসার্জারী
ঢাকা মেডিকেল কলেজ ও হাসপাতাল।

Prof. Dr. Md. Shafiqul Islam

MBBS, MS, PhD (Japan)
Fellow, Endovascular and Stroke Surgery
(Japan, India, Germany)
Head of the Department, Neurosurgery
Dhaka Medical College and Hospital, Dhaka.

নাম • Motium

বয়স 50 তারিখ 17/9/23

- Headache
- Neck pain
- Radiate to Rt hand
- Headache
- LBP.
- Epigastric pain
- Both knee pain

Rx

HTN+ DM

Logan

Leauvit
1-00 bms

Renome 25
001

gabap & ER 825
001

Jomax 15 200

Alginic 200

Venomax 20 22

NSAID 250 200





UTTARA CRESCENT HOSPITAL

House No- 21, Road No- 15, Sector No- 03, Rabindra Sarani, Uttara, Dhaka
Phone- 8912744, 8932430, 01917704150-9

Identity No.	231206466	Visit Date	16 December, 2023
Patient Name	MORIUM KHATUN	Age / Sex	50 / Female
Disease		Instrument	OLYMPUS-CV-150
Referring Dr.	Prof. Mohibur Rahman, MBBS, FCPS, MD	Cabin / Bed	OPD

ENDOSCOPIC PROCEDURE REPORT

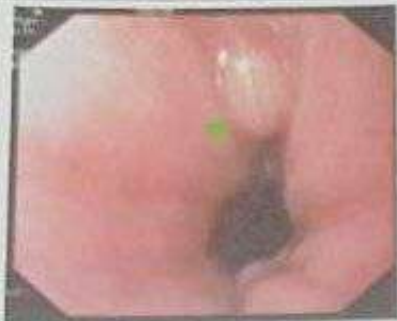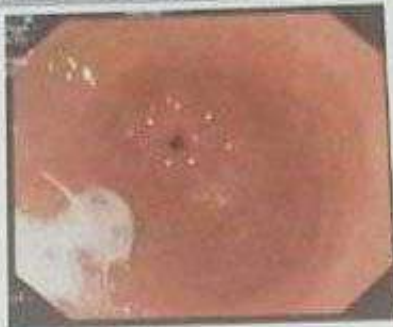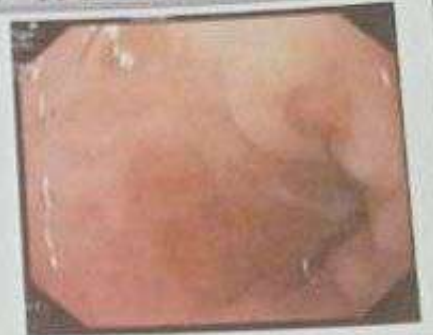

Procedure : UPPER G. I. TRACT ENDOSCOPY

Indication :

Medication : 10% Xylocaine Spray (Pharyngeal)

FINDINGS :

- **Oesophagus:-**
One small size sub mucosal lesion seen at the lower end.
- **Stomach:-**
The mucosa of the body and antrum appear inflamed.
- **Duodenum:-**
The bulb, post-bulbar area and second part appear normal.
- **Biopsy:-** Not taken.

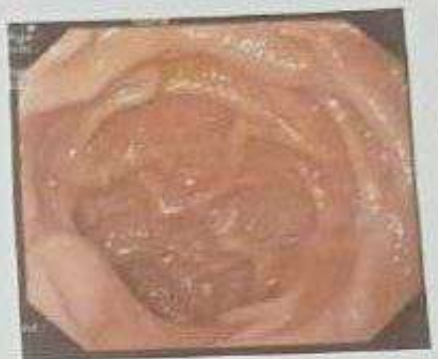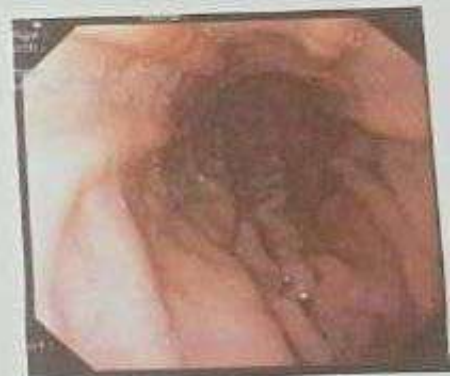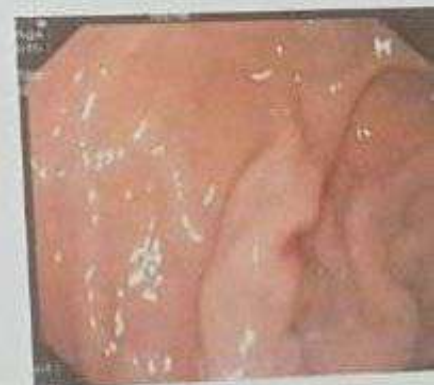

COMMENTS :

Sub mucosal tumour of oesophagus with gastritis.

11/14/23
Prof. Mohammad Mohibur Rahman
 MBBS, FCPS (Medicine), MD (Gastroenterology)
 Professor & Head, Dept. of Gastroenterology
 Uttara Adhunik Medical College

Prof. Dr. Mohammad Mohibur Rahman

MBBS, FCPS (Medicine) MD (Gastroenterology)
Vice-Chief Gastroenterology & Liver Disease Specialist
Professor & Head of the Department Gastroenterology
Uttara Adhunik Medical College

Reg No : 23093805

Sl No : 010

Name : MORIUM KHATUN

Age : 50Y 2M 27D

Sex : Female

Weight :

Height :

Visit Date : 17-Dec-2023

Dr Code : M337

C/C: Feels better
O/E: NAD
BP-120/70 mm of Hg

R_x

Treatment:

<u>Name of the drug</u>	<u>Dose</u>	<u>Timing</u>	<u>Duration</u>
Tab Mave 135 mg	½ -0- ½	¼ hr before meal	2 months
Cap Opal 10 mg	1-0- 1	¼ hr before meal	2 months
Vono Kit	one strip	twice daily	10 days (20)

R/H: HTN

Advice:

Endoscopy upper GIT- after one year


Prof. Mohammad Mohibur Rahman
MBBS, FCPS (Medicine), MD (Gastroenterology)
Professor and Head
Department of Gastroenterology
Uttara Adhunik Medical College



For Apps Download

For Appointment
Hotline No: 106

Web: [www.uttaraadunik.com](#)



Scan For Tele-Consultation

