

LABAID LIMITED (DIAGNOSTICS)

License No: HSM4510309
Reg. Code: HSM25005

House 1, Road 4
Dhanmondi, Dhaka 1205
Tel: 41060908-18, 58610793-8

PT. NAME : MR./MRS. MR. CHANDAN DEBNATH

Ref. by PROF. MAMUN AL MAHTAB (SHWAPNIL) MBBS. MSc (Gastro.) (London)
MD (Hepato.), FACP (USA), FICP (India), FRCP (Ireland), FRCP (London)

CLINICAL INFORMATION	300196408
-----------------------------	-----------

Age	41	Sex	M	F
-----	-----------	-----	---	---

PT. No.	OPYD-24-41879
---------	----------------------

Date of Delivery	10-08-2023
------------------	-------------------

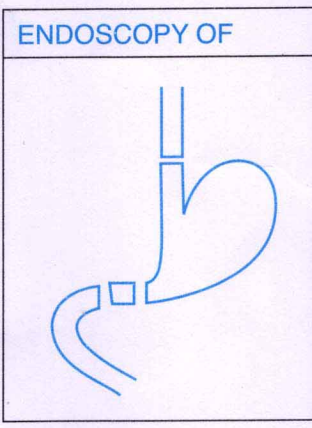

ENDOSCOPY OF

COMMENTS.

ADVICE

CONSULTANT

THANK YOU FOR REFERRING THIS PATIENT FOR ENDO-GASTROSCOPY
VIDEO ENDOSCOPY WAS PERFORMED ON "OLYMPUS"

- OESOPHAGUS** : Normal. No lesion seen.
- STOMACH** : Erosions seen in antrum.
- DUODENUM** : Bulb and post-bulb areas are normal.
- BIOPSY** : Not taken.
- CLO-TEST** : Not done.
- PHOTO** : 1 x 4.
- COMMENT** : Gastric erosion.
- ADVICE** : Urea breath test (UBT).

(Signature)
10 AUG 2023

PROF. DR. MAMUN AL MAHTAB (SHWAPNIL)
MBBS (Dhaka), MSc (Gastroenterology) (London)
MD (Hepatology), FACP (USA),
FICP (India), FRCP (Ireland), FRCP (London)
Professor & Divisional Head, Interventional Hepatology Division
Bangabandhu Sheikh Mujib Medical University