



আধুনিকতার ছোঁয়ায়...

লক্ষীপুর ডায়াগনস্টিক সেন্টার

Laxmipur Diagnostic Center

01795-81 33 81

ID NO : 527

Patient's Name : Mrs. Jaheda Sultana

Ref. By : Prof.Dr.A.K.M. Monoarul Islam MBBS,BCS(H),MD(Nephrology)

Specimen : Blood

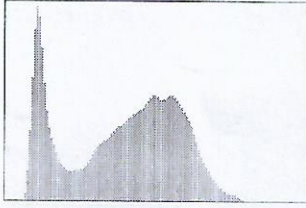



Date : 15/07/2023

Age : 35 Year

Sex : Female

(Relevant estimations were carried out by URIT-3000 Automated Haematology Analyzer & checked manually)

HAEMATOLOGY REPORT

Parameter	Results	Unit	Reference Values	Histogram
Haemoglobin(Hb) R(Westergren)	5.5 110	g/dl mm/1st hr	M:12.0-18.0, F:11.5-16.5 g/dl M:0-10, F:0-20 mm/1st hr	
TOTAL WBC COUNT	6,500	/cumm	4,000 - 11,000 /cumm	
DIFFERENTIAL COUNT				
Neutrophils	68	%	40 -70 %	
Lymphocytes	25	%	20-50 %	
Monocytes	04	%	02-10 %	
Eosinophils	03	%	01-06 %	
Basophil	00	%	00-01 %	
TOTAL CIR. EOSIONOPHIL COUNT	195	/cumm	40 - 450 /cumm	
TOTAL PLATELET COUNT(PC)	203,000	/cumm	1,50,000-4,50,000 /cumm	
MPV	7.7	m ³	7.0 -11.0 m ³	
PDW	9.6	%	10 - 18 %	
PCT	0.15	%	0.2 - 0.5 %	
P-LCC	29	fL	12 - 135 fL	
P LCR	14.3	%	13.0 - 43.0 %	
PLT COUNT	1.45	m/ul	M: 4.5-6.5, F: 3.8-5.8 m/ul	
HCT/PCV	11.7	%	M: 40-54%, F: 37-47%	
MCV	81.3	fL	76-94 fL	
MCH	27.5	pg	27-32 pg	
MCHC	34.1	g/dL	29-34 g/dl	
RDW-SD	44.3	fL	37.0 - 54.0 fL	
RDW-CV	15.1	%	11.5 - 14.5%	

CPBF:

RBCs are normochromic and normocytic with marked rouleaux formation.

WBCs are mature with above count & distribution.

Platelets are adequate in number with normal in morphology.

Comment: Normochromic normocytic anaemia with significant high ESR.

Dr. Monira Parveen

MBBS, MD (Pathology)

Assistant Professor (Pathology)

Rajshahi Medical College

শেরশাহ রোড (পপুলার সংলগ্ন-পূর্ব সাইড), লক্ষীপুর, রাজশাহী।



Reg: HSM/1431