

Name: GOLAM SAROWAR
 Patient ID: 542231
 DOB: 14 April 1972

Sex: Male
 Ethnicity: Asian

Height: 171.0 cm
 Weight: 70.0 kg
 Age: 50

Referring Physician: HC

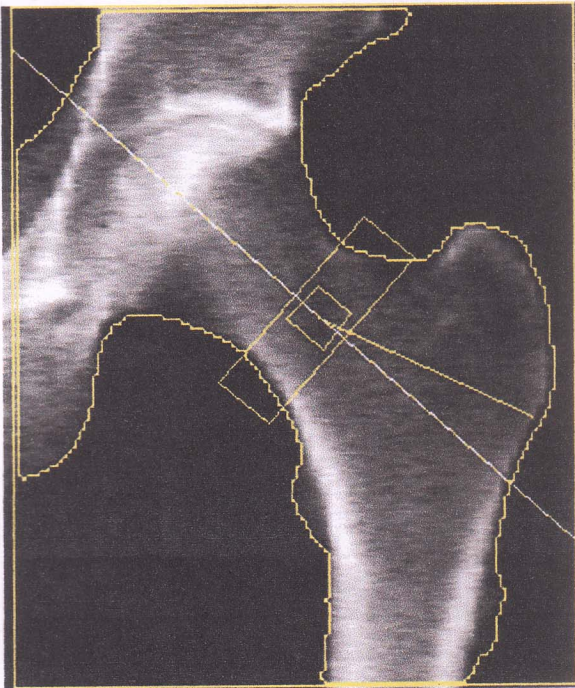

Image not for diagnostic use
 124 x 150
 NECK: 49 x 15

Scan Information:

Scan Date: 20 December 2022 ID: A12202205
 Scan Type: f Left Hip
 Analysis: 20 December 2022 09:48 Version 13.5.3
 Hip
 Operator:
 Model: Discovery Wi (S/N 88604)
 Comment:

DXA Results Summary:

Region	Area (cm ²)	BMC (g)	BMD (g/cm ²)	T-score	Z-score
Neck	5.42	3.43	0.633	-2.2	-1.4
Total	46.12	38.20	0.828	-1.4	-1.0

Total BMD CV 1.0%
 WHO Classification: Osteopenia
 Fracture Risk: Increased

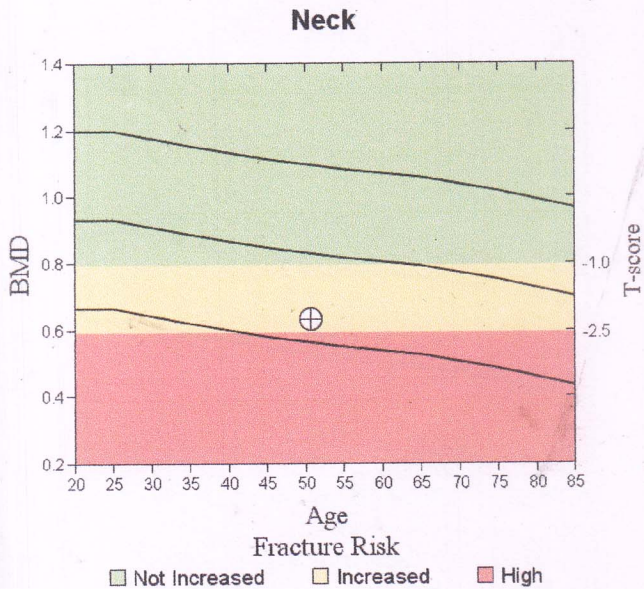

Comment:
 Osteopenia

T-score vs. White Male. Source:BMDCS/NHANES White Male. Z-score vs. White Male. Source:BMDCS/NHANES White Male.