

<b>Patient Name</b>	MRS ROKEYA BEGUM		<b>ENDO. NO.</b>	B176377
<b>UHID</b>	AC01.0005013169	<b>Age/Sex</b>	0 / Female	<b>Procedure. No.</b> 26281
<b>Endoscopist</b>	Dr.HARIHARAN M		<b>Ref.Dr</b>	-
<b>O.P / LP</b>	<b>Ward</b>	<b>Date</b>	5/26/2023	<b>Time</b> 2:46:35PM

**GASTROSCOPY REPORT**

**OESOPHAGUS**

PROXIMAL : Normal

DISTAL : Normal

OG JUNCTION : Normal

**STOMACH**

FUNDUS : Normal

BODY : TWO POLYPS SNARED AND RETRIEVED

ANTRUM : Normal

PYLORUS : Normal

**DUODENUM**

BULB : Normal

2nd Part : Normal

BIOPSY : YES

**IMPRESSION**

**GASTRIC POLYPS  
SNARE POLYPECTOMY**

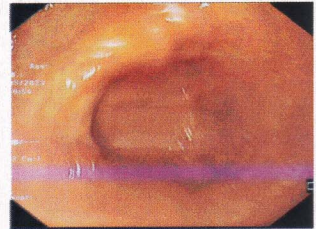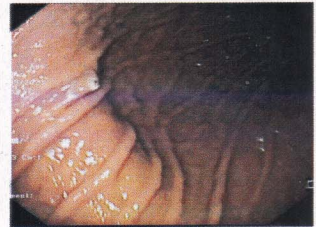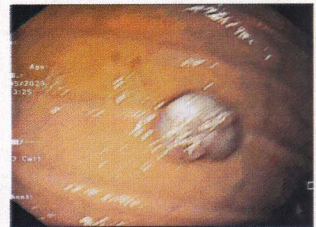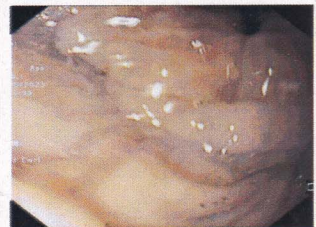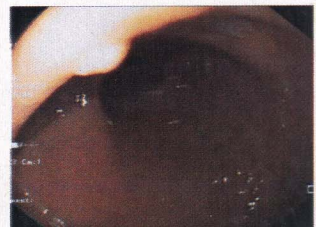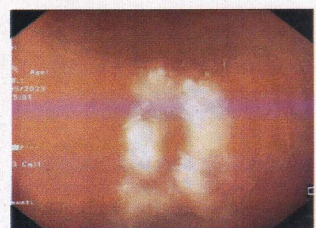

*Dr. Hariharan M*  
**Dr.HARIHARAN M**