



CONSULTATION SUMMARY

UHID	: 10031015	Patient Name	: Mrs. KAMRUN NESA
Age/Sex	: Female/72 Yr 0 Mth 0 Days	Doctor name	: Dr Ali Nafisa
Visit No	: Revisit	Visit Date	: 22/07/2023 6:44PM
Telephone	: 01718521706	Referred by	:
Address	: ELEPHANT ROAD H - 129 DHAKA DHAKA BANGLADESH		

CHIEF COMPLAINTS

lump

VITALS

Date Time	Height	Weight	Temp.	Pulse	BP	BMI	BSA	SPO2
22/07/2023 6:52 PM	151.5 cm	72.5 kg	97.6 F	95 /min	130/80	31.59	1.69	99 %

HISTORY

Ref by : ISRAT LCH customar care

Family History: Positive

Marital status: Married,

No of children:6

Menstruation: Postmenopausal

Contraception: Oral pills

Medical History: HTN, DM,

HPR Core Rt breast lump :19.7.23 :IDC G2

Mammo : 17/07/23: BIRADS 2

USG Of both breast and axilla : 22.50mm @ 9 o'clock

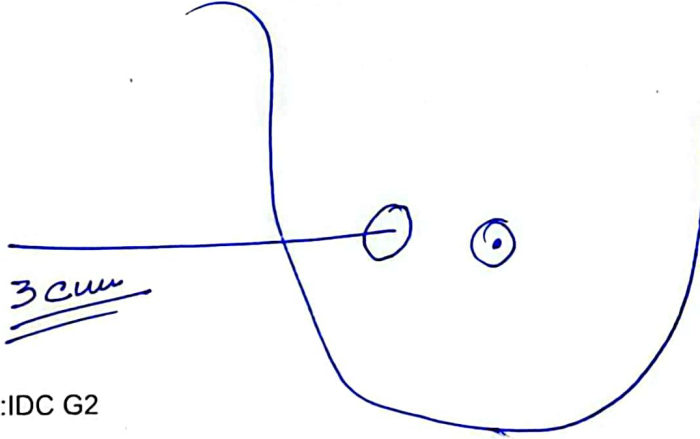

EXAMINATION

Breast Examination:

Breast Cup: D

Note: 3 cm, 9-10 O'Clock position, 3 cm away from Nipple, Axilla

- Bone scan
- USG guided FNAC
- CT scan -> chest, Abdo.
- CBE, HbA1c, Pelvis
- S. creatinine
- ECG, Echocardiogram
- HbA1c Lev.
- urine R.M.E.
- x ray

DIAGNOSIS

IDC G2 (Rt breast) axilla not evaluated.

MANAGEMENT PLAN

IHC for ER, PR, Her2, Ki67% LCH

USG of both breast & Axilla by Dr. Momotaz Rahman