

NAME:	MRS Rafiza	AGE:	45	Years	SEX:	Female.
REFD. BY:	Asst. Prof. Dr. Nargis Sultana (MBBS, FCPS gyn and obs)					
SONOGRAM OF:	TVS	I.D. No.	64354	DATE:	3-Jul-23	

**USG OF TVS (FEMALE)**

Urinary bladder	Empty.
Uterus	Uterus is enlarged in size (AP: 4.9cm) and Anteverted in position.
Myometrium	The myometrium is heterogenous. There are multiple
Endometrium	hypoechoic structure noted in myometrium, largest one is in posterior myometrium (2.4x1.7 cm), 2nd one is in anterior wall (1.5x1.0 cm).
Cervix	The endometrium is normal in thickness (0.4cm) with centrally placed. There is no foreign body or collection seen in the uterine cavity.
Adnexa	Cervix is normal in size (2.2cm) and shape.
Cul de sac	Both the ovaries are enlarged in size and shape (Right : 4.0x2.7x3.9cm, vol:22 cc. Left:7.6x3.6x4.4 cm, vol: 65cc). There is a cystic lesion with internal echoes ( ground glass appearance ) in both ovaries, (right cyst: 2.6x1.5 cm, left cyst: 5.6x3.5x4.5 cm, vol: 47 cc).
	No collection is seen in the Pouch of Douglas.

**Comment:** *Bulky uterus with adenomyosis with multiple intramural uterine fibroid. Enlarged both ovaries with bilateral chocolate cyst.*

*[Signature]*

03-Jul-23  
**Dr. FARZANA HUSSAIN BONNY**  
 MBBS, DMU  
 Special training on TVS,  
 Color Doppler, 4D, Anomaly scan  
 Sonologist

**কিমিয়া বিশেষজ্ঞ সেন্টার**

১৫ মাথা মোড়, শালগাড়িয়া, পাবনা  
 ২৫৮৮ ৮৪২৯৯২, ০১৯৫৮ ৪১৫৫২২, ০১৭১১ ৪৮৯৭১১



ID Label

UNID: ..... IP No: ..... Bed No: ..... Date & Time: 27.07.23

Patient's Name: Rafesa Akter. Age: 15 Yrs. Sex:  M  F

Height: ..... cm Weight: ..... kg Anaesthesia Type: .....

Surgeon Name: .....

Date of Operation : 27.07.23.

Pre-operative Diagnosis :

Operation Performed : Fractional Curettage (Diagnostic D&C)

Post-operative Diagnosis :

Surgeon : Prof Dr. Jannatul Ferdous.

Assist : 1) ..... 2) .....

Anaesthesiologist:

Scrub Nurse :

Incision :

Findings : With all aseptic precaution proper washing & drapping was done.

On B/M/E :- Uterus - 10 cms, Afr, mobile.  
 Adnexae - free.

At first endocervical curettage was done & small amount of normal tissue came out. Then cervical dilatation was done by Hagenl dilator. Endometrial circumferential Curettage was done & moderate amount of normal tissue came out. Bleeding was average. All specimens sent for histopathology.



**INVESTIGATION REPORT**

<b>Lab No</b>	: 68300	<b>Order No.</b>	: IP24/4107
<b>Patient Name</b>	: Mrs. RAFEZA AKHTER	<b>HIN</b>	: 10030426
<b>Age/Gender</b>	: 45 Yrs/Female	<b>Sample Collected</b>	: 27/07/2023 04:33PM
<b>Contact No.</b>	: 01798119496	<b>Sample Received</b>	: 27/07/2023 05:23PM
<b>Bed No/Ward</b>	: CB-30 / CHEMO THARAPY-DAY CARE	<b>Delivery Date</b>	: 30/07/2023 05:47PM
<b>Referred By</b>	: Prof. Dr. Jannatul Ferdous	<b>Report Status</b>	: Finalized

**HISTOPATHOLOGY - MEDIUM SPECIMEN**

**HISTOPATHOLOGY**

Lab No: H- 809/23.

**Specimen:**  
 Endometrial tissue.

**Gross Examination:**  
 Specimen consists of multiple gray brown pieces of tissue measuring 4 cc in volume. Embedded as such in two cassettes.

**Microscopic examination:**  
 Sections show polypoid pieces of endometrial tissue. These reveal simple endometrial hyperplasia.  
 No malignancy is seen.

**Diagnosis:**  
Simple endometrial hyperplasia

Prepared By  
 Md. Shawon Howlader

*Assoc Prof Dr. Mohammad Mahmudul Huda*  
 MBBS, MD (Path, BSMMU)  
 Consultant Histopathology

**IMPORTANT INFORMATION**  
 The laboratory test results should be clinically interpreted by qualified and registered medical practitioners. The laboratory test results should be clinically related by the referring physician. The reported results depend on the quality of the samples and sensitivity/ specificity of the test methods. Inter-laboratory variations may be found in test results, and Labaid Cancer Hospital and Super Speciality Center shall not incur any liability due to such variance. This test report is not valid for medico-legal purpose. Due to unexpected circumstances, the report delivery may rarely be delayed.

Printed at: 30/07/2023 18:23 Page: 1 Of 1

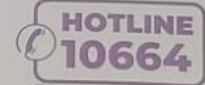

INVESTIGATION REPORT

Lab No	: 68301	Order No.	: IP24/4108
Patient Name	: Mrs. RAFEZA AKHTER	HIN	: 10030426
Age/Gender	: 45 Yrs/Female	Sample Collected	: 27/07/2023 04:32PM
Contact No.	: 01798119496	Sample Received	: 27/07/2023 05:23PM
Bed No/Ward	: CB-30 / CHEMO THARAPY-DAY CARE	Delivery Date	: 30/07/2023 05:46PM
Referred By	: Prof Dr Jannatul Ferdous	Report Status	: Finalized

HISTOPATHOLOGY - SMALL SPECIMEN

HISTOPATHOLOGY

Lab No: H- 808/23.

Specimen:  
Tissue from endocervix.

Gross Examination:  
Specimen consists of tiny pieces of tissue measuring 0.2 cc in volume. Embedded as such in one cassette.

Microscopic Examination:  
Sections show tiny fragments ectocervical and endocervical mucosa.  
No evidence of dysplasia or malignancy is seen.

Diagnosis:  
See description please.

Prepared By  
Md Shawon Howlader

*(Signature)*  
Assoc Prof Dr Mohammad Mahmudul Huda  
MBBS, MD (Path, BSMMU)  
Consultant Histopathology

**IMPORTANT INFORMATION**  
The test results should only be interpreted by qualified and registered medical practitioners. The laboratory test results should be clinically correlated by the referring physician. The reported results depend on the quality of the samples and sensitivity/ specificity of the test methods. Inter-laboratory variations may be found in test results, and Labaid Cancer Hospital and Super Speciality Center shall not incur any liability due to such variance. This test report is not valid for medico-legal purpose. Due to unexpected circumstances, the report delivery may rarely be delayed.

Printed By: Shawon

Printed at 30/07/2023 18:23 Page: 1 OF 1



**CONSULTATION SUMMARY**

UHID	: 10030426	Patient Name	: Mrs. RAFEZA AKHTER
Age/Sex	: Female/45 Yr 0 Mth 0 Days	Doctor name	: Prof Dr Jannatul Ferdous
Visit No	: Revisit	Visit Date	: 13/07/2023 11:42AM
Telephone	: 01798119496	Referred by	:
Address	: SOBUR TOWER LAHIRI PARA PABNA SADAR AMIN UDDIN SARAK PABNA RAJSHAHI BANGLADESH		

**CHIEF COMPLAINTS**

Menorrhagia- 1.5 year.  
 H/O fibroid uterus with adenomyosis and chocolate cysts  
 H/O <sup>fatigue</sup> ~~fatigue~~ Dinogen and Origidix for 3 months  
 No w on Elagox since 10 months.  
 M/H:  
 Preiod regular

Obs/ H:  
 P: 2 (LUCS)  
 ALC- 13 years

Co morbidity:  
 Hypothyroidism  
 HTN

**VITALS**

Date Time	Height	Weight	Temp.	Pulse	BP	BMI	BSA	Pain	SPO2
13/07/2023 12:51 PM	154 cm	75 kg	98.2 F	86 /min	120/80	31.62	1.73	Hurts Little Bit	99 %

**PLAN OF CARE**

IF HPR is normal then conservative treatment  
 Elagox for 3 months and then Dinogest for 1 year with follow up.  
 Inj. T/T 1 amp I/M stat.

Collect your Medicine/Investigation prescription from any Billing counter.  
 you may pay your Hospital bills and book your Doctor's appointment online. Please  
 www.labaidcancer.com  
 make prior appointment for your next schedule visit: Appointment Cell Center  
 no. 09666-710001

Prof Dr Jannatul Ferdous

**LABAID CANCER HOSPITAL AND SUPER SPECIALITY CENTRE**

26 Green Road, Dhanmondi, Dhaka 1205, Customer Care: 09666710001, 09666710664  
 Web: www.labaidcancer.com, Email: info@labaidcancer.com



**CONSULTATION SUMMARY**

UHID	: 10030426	Patient Name	: Mrs. RAFEZA AKHTER
Age/Sex	: Female/45 Yr 0 Mth 21 Days	Doctor name	: Prof Dr Jannatul Ferdous
Visit No	: Revisit	Visit Date	: 03/08/2023 1:44PM
Telephone	: 01798119496	Referred by	:
Address	: SOBUR TOWER LAHIRI PARA PABNA SADAR AMIN UDDIN SARAK PABNA RAJSHAHI BANGLADESH		

**VITALS**

Date Time	Height	Weight	Temp.	Pulse	BP	BMI	BSA	Pain	SPO2
03/08/2023 1:48 PM	154 cm	74 kg	97.6 F	82 /min	100/70	31.2	1.72	Hurts Little Bit	99 %

**HISTORY**

Got several treatment for  
H/O D & C (diagnose) on 27.07.23  
Endometrial hyperplasia  
HPR: No malignancy

**DIAGNOSIS**

Adenomyosis and bilateral chocolate cyst.  
Hypothyroidism with Hypertension *Endometrial hyperplasia*

**MANAGEMENT PLAN**

Adv:  
TAH with BLSO

\* Please collect your Medicine/Investigation prescription from any Billing counter.  
\* Now you may pay your Hospital bills and book your Doctor's appointment online. Please visit [www.labaidcancer.com](http://www.labaidcancer.com)  
\* Please make prior appointment for your next schedule visit. Appointment Cell Center  
Phone No: 09666710001

Prof Dr Jannatul Ferdous