

ইউরোলজি বিশেষজ্ঞ ও সার্জন  
 ডা: মারুফ আহমদ  
 এমবিবিএস, বিসিএস (স্বাস্থ্য), এমএস (ইউরোলজি)  
 সিজনী, যুক্রমণী, যুক্রমণি, প্রস্টেট রোগ  
 পুরুষ সের ও বন্ধ্যতা চিকিৎসায় বিশেষজ্ঞ ও সার্জন  
 এন্ডোস্কপিক, ল্যাপারোস্কপিক ও লেজার সার্জন  
 সহকারী অধ্যাপক, ইউরোলজি বিভাগ  
 শহীদ সোহরাওয়ার্দী মেডিকেল কলেজ ও হাসপাতাল, ঢাকা  
 মোবাইল : ০১৭১১-৪৭২১৩০

Urology Specialist & Surgeon  
**Dr. Maruf Ahmed**  
 MBBS, BCS (Health) MS (Urology)  
 Kidney, Ureter, Bladder, Prostate,  
 Male Sex, Infertility Specialist & Surgeon  
 Endoscopic, Laparoscopic and Laser Surgeon  
 Assistant Professor, Dept. of Urology  
 Shaheed Suhrawardy Medical College & Hospital, Dhaka  
 Mobile : 01711-472130

Name : **Mr. Rogio/981am**

Age : **35yr**

Date : **08/06/23**

△ **ED & PMED Varicocele G-3**

**R**

**700 Edysta (2.5mg)**  
 OFOR

**700 Esita (5mg)**  
 OFOR

**CP E-cop (400mg)**  
 2A0A0

**CP Androcap (40mg)**  
 OFOR (40mg)

**700 Zinc-B**  
 2A0A0

**700 Robc (20mg)**  
 2A0A0 & 0010-7d-2A0A1

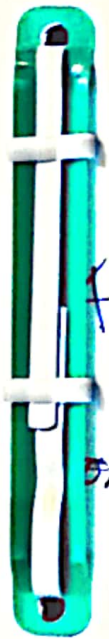

Adv: **RES<sup>N</sup> S Testesteron<sub>01</sub>**  
 URINE RAME **Seminal analysis**  
 DRAPPLOR study of **testicular vessels.**

সেখার : **ইনসারফ বারাকাহ কিডনি এন্ড জেনারেল হাসপাতাল**

১১ শহীদ সাজউদ্দিন আহমেদ সড়ক, মগবাজার, ঢাকা-১২১৭। কলকোর্ড: ০১৭১১-৪৪৭৭৪৪-০১৭১১-০০১১১১



**BIOCHEMISTRY REPORT**

Invoice No.	410035	Patient ID	2326060	Invoice Date	08-06-2023 03:54 PM
Pt Name	Mr Robiul Islam			Age: Y-35/ M-/ D-	Gender: Male
Ref By	Asst. Prof. Dr. Maruf Ahmed MBBS, BCS, MS.				
Specimen: Blood	Sample Collected	08-06-2023	3:58 PM		
	Report Generated	10-06-2023	3:02 PM		

(Estimations are Carried out by Siemens Dimension Exl Max / BECKMAN COULTER AU 400 Random Access Chemistry Analyzer)

TEST NAME	RESULT	REFERENCE VALUE
Random Blood Sugar (RBS)	5.23 mmol/L	Normal: 4.44 – 7.78 Pre-diabetic: 7.78 – 11.10 Diabetic: > 11.10

Checked By

Medical Technologist  
INSAF BARAKAH HOSPITAL

Afroza Arefin  
B.Sc (Hon's), M.Sc (R.U)  
Biochemistry & Molecular Biology  
Biochemist, IBKGGH, Dhaka

Prepared By: Nayeem

Printed By: mamun

Printing Date: 10-06-2023 3:02:42 PM



## IMMUNOLOGY REPORT

Invoice No.	410035	Patient ID	2326060	Invoice Date	08-06-2023 03:54 PM
Pt Name	Mr Robiul Islam			Age: 35Y	Gender: Male
Ref By	Asst. Prof. Dr. Maruf Ahmed MBBS, BCS, MS.				
Specimen: Blood	Sample Collected	08-06-2023	3:58 PM		
	Report Generated	10-06-2023	3:02 PM		

(Estimations are Carried out by Siemens Immulite 2000 / Siemens ADVIA Centaure CP / BECKMAN COULTER Access-2 Random Access Immunoassay Analyzer)

TEST NAME	RESULT	REFERENCE VALUE
Testosterone	2.06 ng/mL	1 - 17 Years Girls: < 1.588 1 - 18 Years Boys: < 10.03 Male: 2.20 - 10.5 Female: < 1.00

  
Checked By

  
Medical Technologist  
INSAF BARAKAH HOSPITAL

  
Afroza Arefin  
B.Sc (Hon's), M.Sc (R.U)  
Biochemistry & Molecular Biology  
Biochemist, IBKGH, Dhaka

Prepared By: Nayeem

Printed By: mamun

Printing Date: 10-06-2023 3:02:53 PM



## CLINICAL PATHOLOGY REPORT

Invoice No.	410035	Patient ID	2326060	Invoice Date	08-06-2023 03:54 PM
Pt Name	Mr Robiul Islam			Age: Y-35/ M-/ D-	Gender: Male
Ref By	Asst. Prof. Dr. Maruf Ahmed MBBS, BCS, MS.				
Specimen: Urine	Sample Collected	08-06-2023	3:58 PM		
	Report Generated	10-06-2023	3:03 PM		

### URINE ROUTINE EXAMINATION

TEST NAME	RESULT
<b>PHYSICAL EXAMINATION</b>	
Colour	Straw
Appearance	Hazy
Sediment	( + )
<b>CHEMICAL EXAMINATION</b>	
Reaction	Acidic
Albumin	( + )
Sugar (reducing substance)	Nil
<b>MICROSCOPIC EXAMINATION</b>	
Pus Cell	2 - 3 /HPF
Epithelial Cell	1 - 2 /HPF
RBC	Nil
Granular Cast	Nil
WBC Casts	Nil
Pus Cells Cast	Nil
Cellular Cast	Nil
Spermatozoa	Nil
Amorph. Phosphate	Nil
Calcium Oxalate	Nil
Urates	Nil
Triple Phosphate	Nil
Calcium Carbonate	Nil
Yeast Cells	Nil
Hyaline Cast	Nil

  
Checked By

  
Medical Technologist  
INSAF BARAKAH HOSPITAL

  
Dr. Jannatul Ferdous  
MBBS, MTM, FCPS (Hematology)  
Associate Professor  
Mugda Medical College, Dhaka

Prepared By: Naycem

Printed By: mamun

Printing Date: 10-06-2023 3:03:01 PM

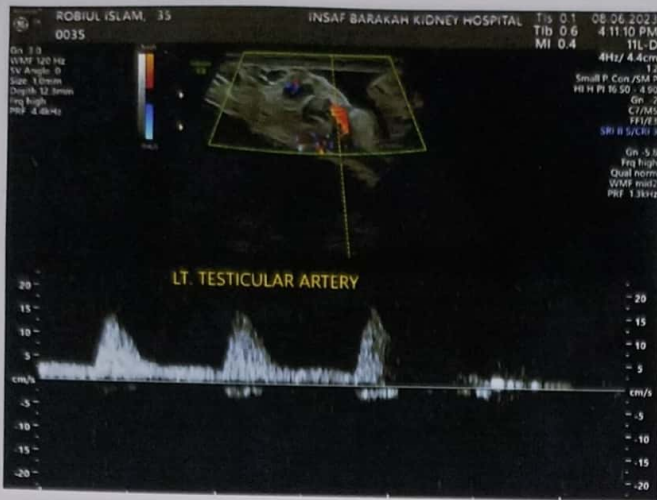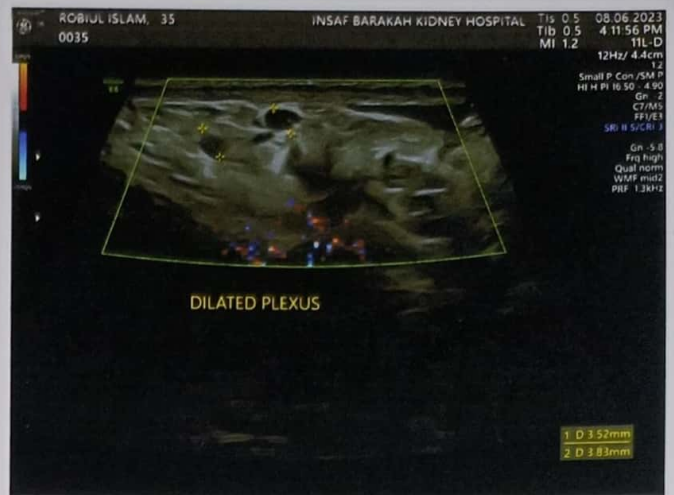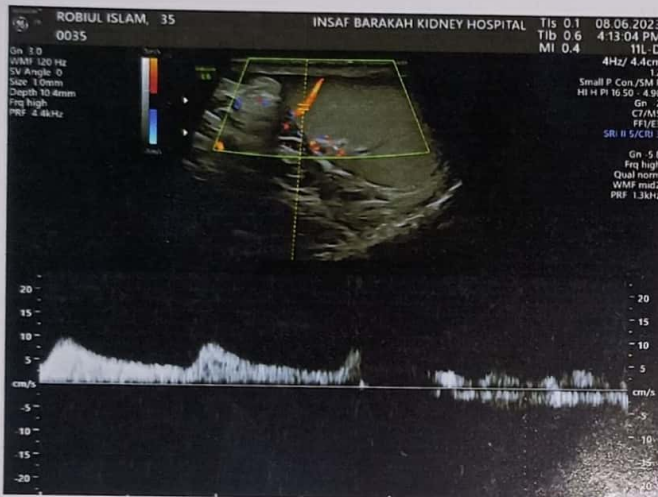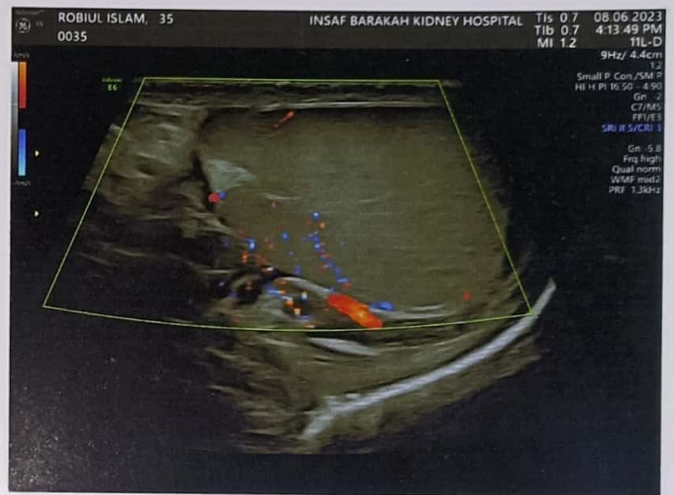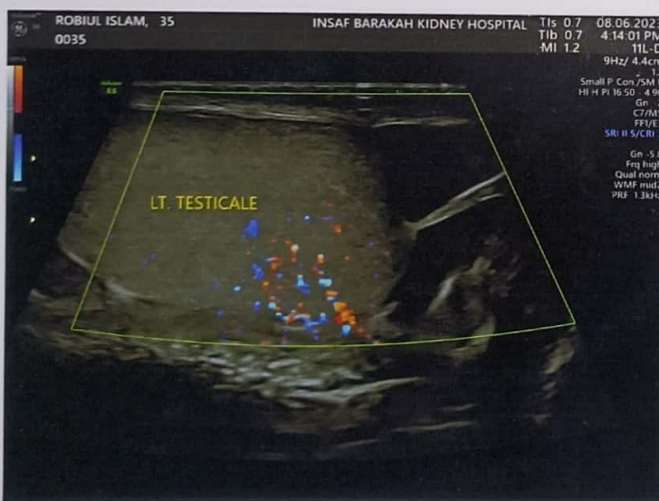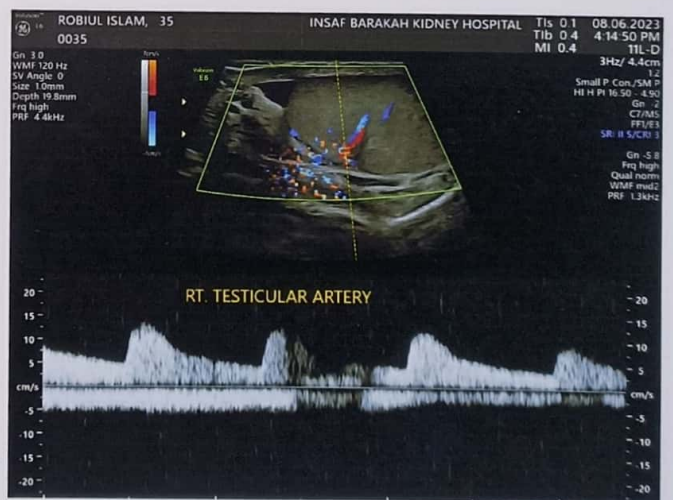

**Department of Radiology & Imaging**

Name	Mr. Robiul Islam	Age	35 Years
Reg.	410035	Sex	M
Refd. By	Asst. Prof. Dr. Maruf Ahmed MBBS, BCS, MS		
USG of	Testicular- Doppler		

**DUPLEX STUDY REPORT**

**Ultrasound Examination of Scrotum:**

The skin layer is normal.  
Subcutaneous layer is hypoechoic & homogenous all over.

**Right Tactical:-** Normal in size shape and echotexture.  
No Micro or macro calcification is noted.

**Left Tactical:-** Normal in size shape and echotexture.  
No Micro or macro calcification is noted.

Both spermatic cord appears normal.


Both testicular arteries have normal blood flow.

Blood flow in both testicular artery and testicular veins appear within normal limit.  
No venous thrombosis or arterial insufficiency was observed.

**Pampiniform venous plexus are dilated in both sides, more in left side. May due to varicocele.**

**Comment: Bilateral varicocele, more in left side.  
Normal arterial blood flow in both testicle.**

  
Transcript By: Dalia

  
**Dr. A.K. Al Miraj**  
MBBS, DMU, MPH, MS (vas), PhD (vas)  
Research Assistant  
Vascular Surgery Department  
BSMMU

