



MOON SPECIALIZED HOSPITAL LTD.

Computerized Diagnostic Complex & Hospital
Jhawtola, Cumilla.

Helpline: 01766556655

Identity No.	631220	Visit Date	02 February, 2023
Patient Name	MRS,ROKEYA BEGUM	Age / Sex	48 / Female
History	N/A	Instrument	N/A
Referrer	PROF.DR.IZAZUL HAQUE.MBBS.BCS.(H).FCPS(MD)(HEPATOLOGY)		

ULTRASOUND EXAMINATION REPORT

Procedure : VIDEO ENDOSCOPY

Indication : N/A

Medication : XYLOCAIN PHARYNGEAL SPRAY

FINDINGS :

• **Oesophagus:-**

The mucosa, vascular pattern, lumen and peristalsis appeared normal.

• **Stomach:-**

Multiple polyp of variable size seen at the body.

• **Duodenum:-**

The bulb, post-bulbar area and second part appear normal.

• **Biopsy:-** Not taken.

COMMENTS :

Gastric polyp.

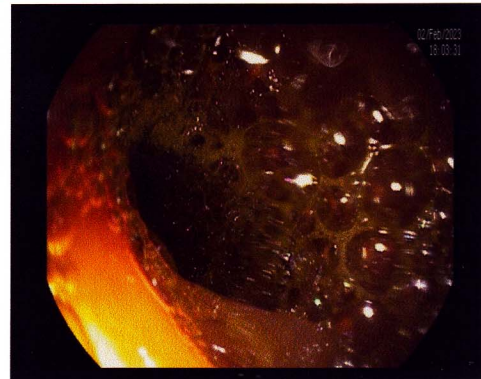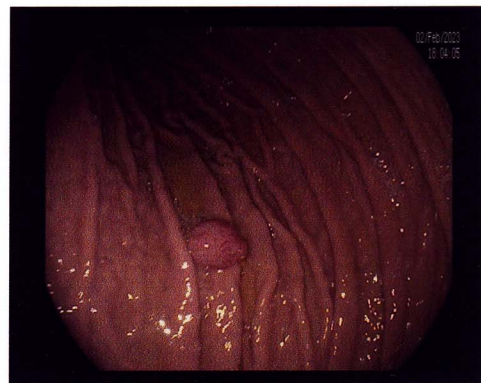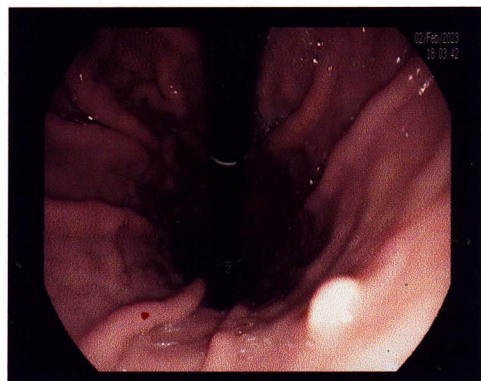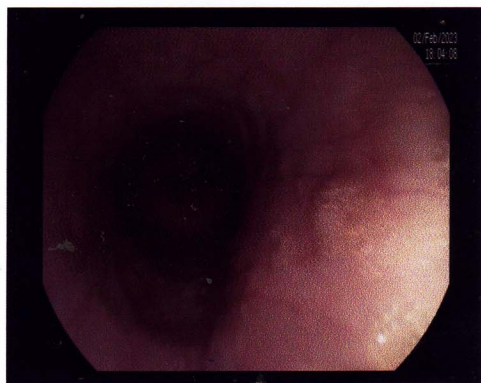

*Adv:
Endoscopic polypectomy*

gll

PROF.DR.MOHAMMAD IZAZUL HOQUE

MBBS.FCPS(MEDICIEN)MD(HEPATOLOGY)

PROFESSOR AND HEAD

HEPATOLOGY,COMILLA MEDICAL COLLEGE