



# পপুলার ডায়াগনস্টিক সেন্টার লিঃ POPULAR DIAGNOSTIC CENTRE LTD.

2 No. English Road, Dhaka - 1100, Bangladesh. Phone : 9574917-21, 01930-021943, E-mail : popularerb@gmail.com  
Head Office : House # 16, Road # 2, Dhanmondi R/A, Dhaka - 1205. Tel : 9669480, Fax : 8611634, E-mail : popular@popularbd.com

Identity No.	22021839	Visit Date	22 August, 2021
Patient Name	Mr. Sharmin Sarwar	Age / Sex	22 / Female
History	N/A	Instrument	N/A
Referrer	Prof. Md. Abdul Alim, MBBS.FCPS.FACP	Bed	N/A

## ENDOSCOPIC PROCEDURE REPORT

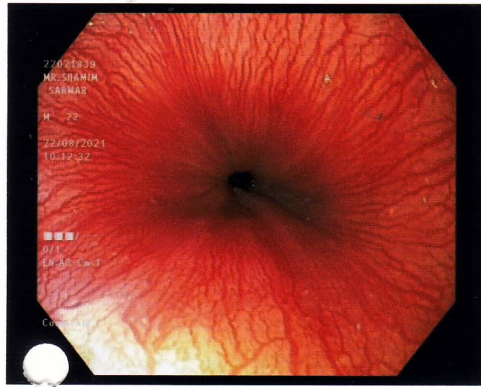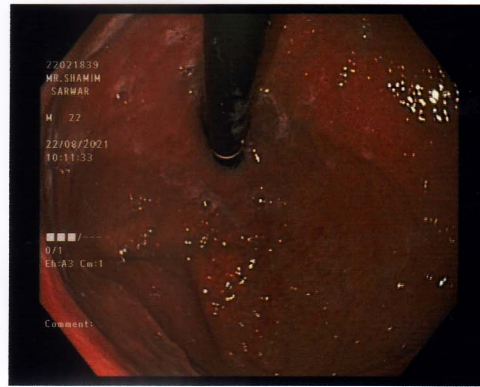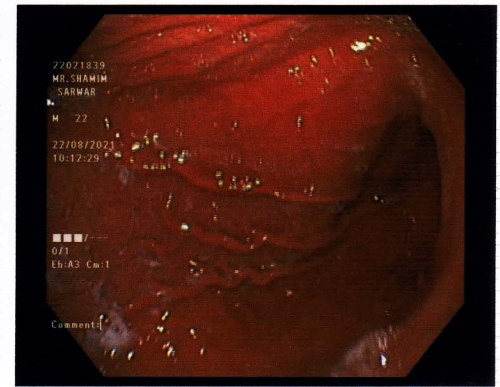

### Procedure : UPPER G. I. TRACT ENDOSCOPY

Indication : N/A

Medication : Xylocaine Pump Spray 10%

### FINDINGS :

**Oesophagus** : Mucosa, lumen, vascular pattern, peristalsis - normal. No varix is seen.

**Stomach** : Some tiny ulcer are seen at antrum. Multiple haemorrhagic erosions are seen at fundus.

**Duodenum** : Bulb normal. Post-bulbar area upto 2nd part - normal.

**Biopsy** : Not taken.

**COMMENTS: Gastric ulcer disease.**

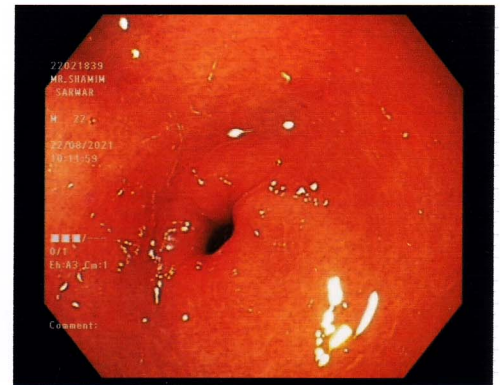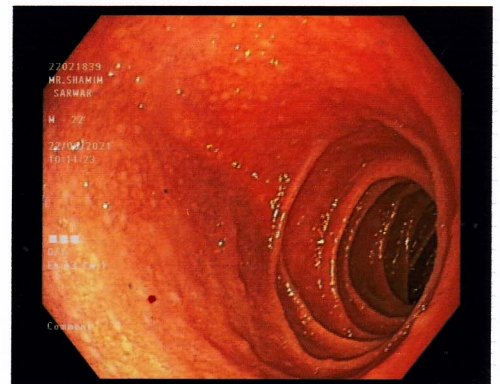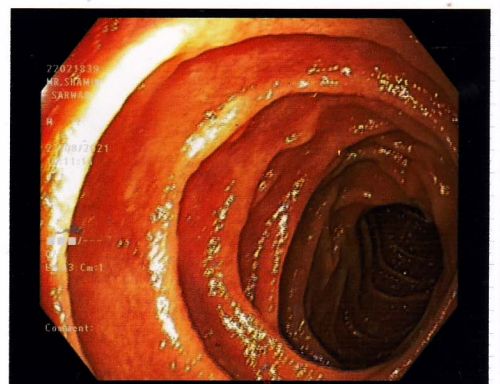

*Dr. S Biswas Sajal*  
MBBS, MD (Gastro)  
Associate Physician  
Dept. of Gastroenterology ShSMCH